



5 -



5 2

BACK OF EAR LESION
BASAL CELL
APR AGE 69

BEST AVAILABLE COPY



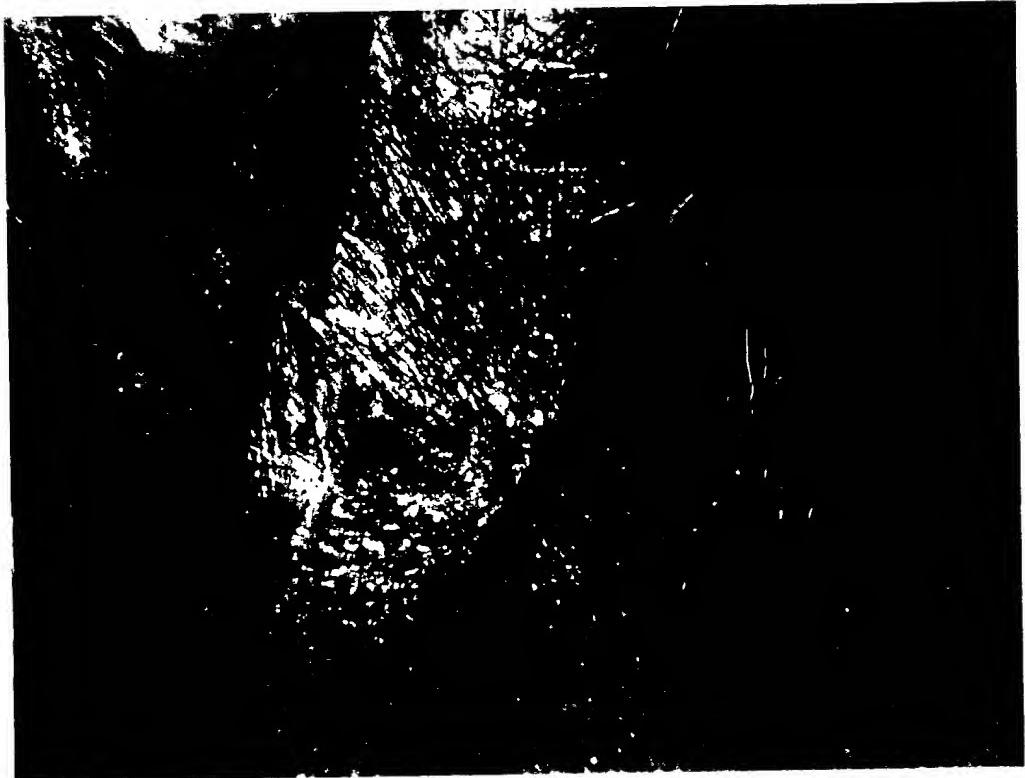

53

BEST AVAILABLE COPY